CHOUHAN MOHAN

30/09/2020 18:53:20

50 Years

Male

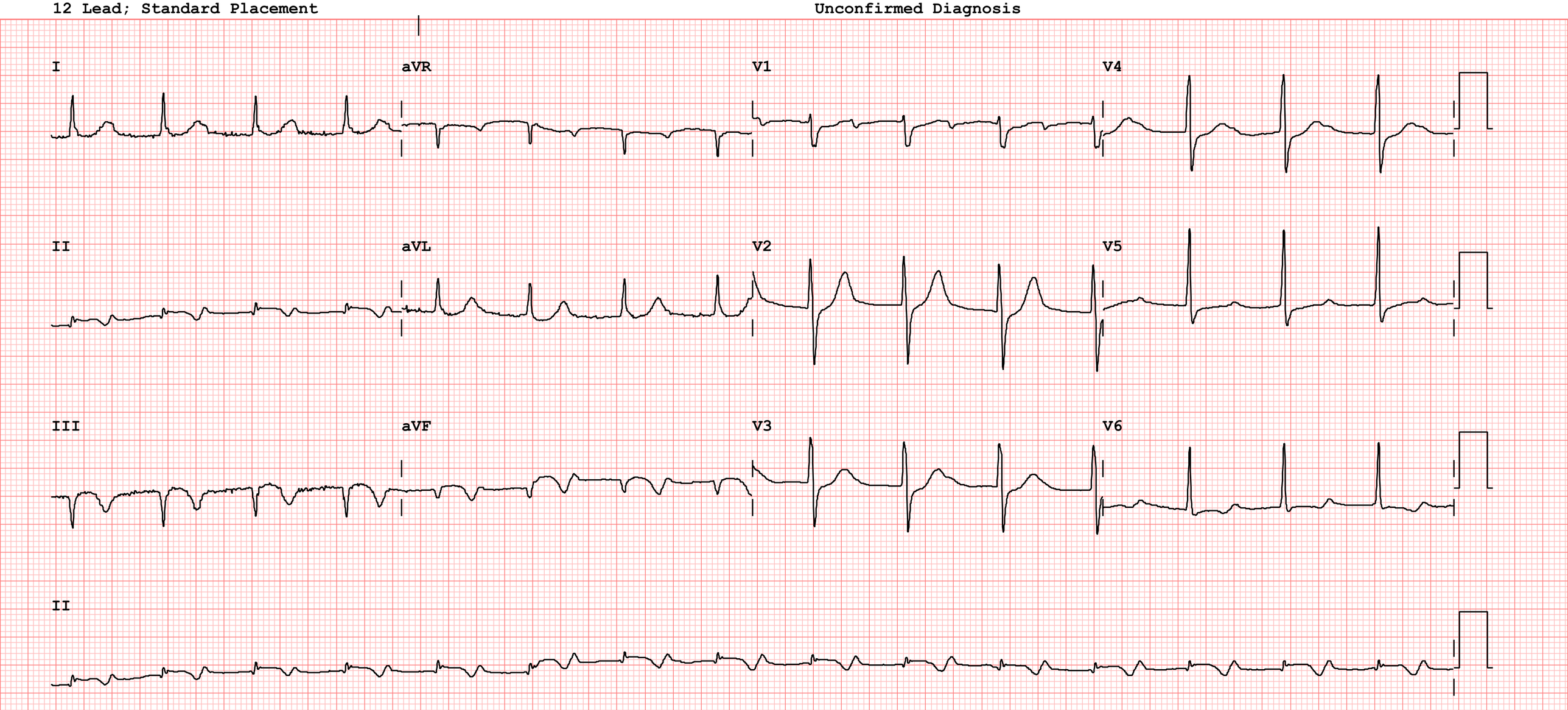
SRINIVASA HEART CENTRE,HNK,WGL.

Rate	90	. SINUS OR ECTOPIC ATRIAL RHYTHM	P axis (-45,135)
RR	667	. PROLONGED PR INTERVAL	PR >210, V-rate 50- 90
PR	258	. INFERIOR INFARCT, RECENT	Q>35mS, ST>0.07mV, T neg, II-aVF
QRSD	91	. BASELINE WANDER IN LEAD(S) V5,V6	
QT	397		
QTcB	486		
QTcF	454		
--AXIS--			
P	181		
QRS	-23		
T	-27		

- ABNORMAL ECG -

12 Lead; Standard Placement

Unconfirmed Diagnosis



Device:

Speed: 25 mm/sec

Limb: 10 mm/mV

Chest: 10.0 mm/mV

F 60~ 0.15-150 Hz

100B CL

P?